

NEET HUMAN REPRODUCTION — THE FEMALE REPRODUCTIVE SYSTEM — PYQS

Max. Marks: 40

Questions: 10

Section A (MCQ) — 10 questions

Q.1 Which of the following is not a component of Fallopian tube? [NEET (UG) 2024]

- (1) Uterine fundus (2) Isthmus
(3) Infundibulum (4) Ampulla

Scan or tap for the
full solution



Q.2 Given below are two statements:

Statement-I: The presence or absence of hymen is not a reliable indicator of virginity.

Statement-II: The hymen is torn during the first coitus only.

In the light of the above statements, choose the correct answer from the options given below :

[NEET (UG) 2024]

- (1) Both Statement-I and Statement-II are true
(2) Both Statement-I and Statement-II are false
(3) Statement-I is true but Statement-II is false
(4) Statement-I is false but Statement-II is true

Scan or tap for the
full solution



Q.3 Arrange the following parts in human Mammary gland, traversing the route of milk ejection.

- A. Mammary duct B. Lactiferous duct
C. Mammary alveolus D. Ampulla
E. Mammary tubule

Choose the correct answer from the options given below:

[RE-NEET (UG) 2024]

- (1) D → C → E → A → B
(2) C → E → B → A → D
(3) C → E → A → D → B
(4) A → C → E → D → B

Scan or tap for the
full solution



Q.4 Match **List-I** with **List-II** relating to human female external genitalia.

List - I		List - II	
A.	Mons pubis	I.	A fleshy fold of tissue surrounding the vaginal opening

List - I		List - II	
B.	Clitoris	II.	Fatty cushion of cells covered by skin and hair
C.	Hymen	III.	Tiny finger-like structure above labia minora
D.	Labia majora	IV.	A thin membrane-like structure covering vaginal opening

Choose the correct answer from the options given below :

[RE-NEET (UG) 2024]

- (1) A-II, B-III, C-IV, D-I (2) A-IV, B-III, C-II, D-I
(3) A-I, B-IV, C-III, D-II (4) A-II, B-III, C-I, D-IV

Scan or tap for the
full solution



Q.5 Arrange the components of mammary gland. (from proximal to distal).

- A. Mammary duct B. Lactiferous duct
C. Alveoli D. Mammary ampulla
E. Mammary tubules

Choose the most appropriate answer from the options given below :

[NEET (UG) 2022 (Phase 2)]

- (1) E → C → D → B → A
(2) C → A → D → E → B
(3) B → C → E → D → A
(4) C → E → A → D → B

Scan or tap for the
full solution



Q.6 Hysterectomy is surgical removal of

[AIPMT 2015 (Cancelled)]

- (1) vas deferens (2) mammary glands
(3) uterus (4) prostate gland

Scan or tap for the
full solution



Q.7 The figure shows a section of human ovary. Select the option which gives the correct identification of either A or B with function/ characteristic.

[NEET 2013 (Karnataka)]



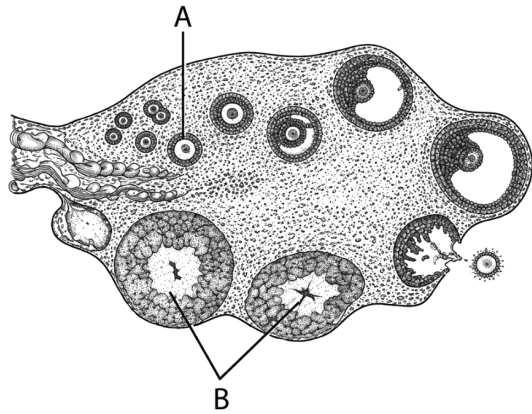

- (1) A- Tertiary follicle - Forms Graafian follicle
 (2) B- Corpus luteum - Secretes progesterone
 (3) A- Primary oocyte - It is in the prophase I of the meiotic division
 (4) B- Corpus luteum - Secretes estrogen

Scan or tap for the full solution



- Q.8** The figure given below depicts a diagrammatic sectional view of the female reproductive system of humans. Which one set of three parts out of I-VI have been correctly identified?

[AIPMT 2011 (Prelims)]



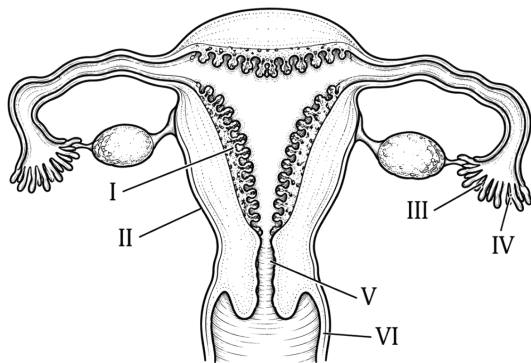

- (1) (I) Perimetrium, (II) Myometrium, (III) Fallopian tube
 (2) (II) Endometrium, (III) Infundibulum, (IV) Fimbriae
 (3) (III) Infundibulum, (IV) Fimbriae, (V) Cervix
 (4) (IV) Oviducal funnel, (V) Uterus, (VI) Cervix

Scan or tap for the full solution



- Q.9** The part of Fallopian tube closest to the ovary is

[AIPMT 2010 (Prelims)]

- (1) Isthmus (2) Infundibulum
 (3) Cervix (4) Ampulla

Scan or tap for the full solution



- Q.10** Bartholin's glands are situated [AIPMT 2003]

- (1) on the sides of the head of some amphibians
 (2) at the reduced tail end of birds
 (3) on either side of vagina in humans
 (4) on either side of vas deferens in humans.

Scan or tap for the full solution



ANSWER KEY

Ques.	1	2	3	4	5	6	7	8	9	10	
Ans.	1	3	3	1	4	3	2	3	2	3	